MOIRANGTHEM, et al. VICI SYNDROME

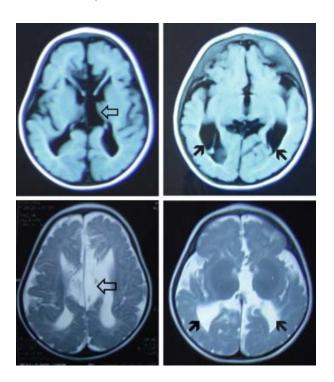

**WEB FIG. 1** Axial T1-weighted (upper panel) and T2-weighted (lower panel) MRI images of the proband at 8 months of age. Corpus callosum agenesis with dorsal cyst is shown by unfilled arrows. Black arrows indicate colpocephaly. Generalized delay in myelination is seen.

Indian Pediatrics Volume 56—July 15, 2019