SUNDARARAJAN, et al.

THORACIC APPENDICOLITH

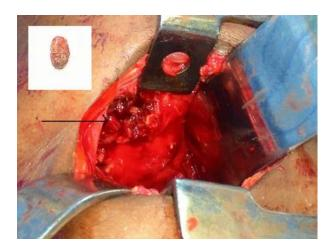

WEB FIG. 1 Operative picture at thoracotomy with defect in posterolateral part of diaphragm (arrow) and the appendicolith retrieved (inset).