Case Reports

Esophageal Atresia and Tracheo-Esophageal Fistula with Right Pulmonary Agenesis

Y.K. Sarin

The association of pulmonary agenesis, with esophageal atresia with or without tracheo-esophageal fistula is exceedingly rare(1-7). This combination complicates anesthesia and usually mitigates against a successful outcome. Only 4 patients are there on record who have survived beyond neonatal period(5-7) and only 2 of them had long-term survivals(7). A similar case is being reported.

Case Report

A 1900 g full term male neonate born to a multi-gravida by normal vaginal

delivery was admitted 19 hours after birth with mild respiratory distress and increased oral secretions. Attempts to pass nasogastric tube were unsuccessful. Examination showed absent right sided breath sounds and a cardiac apex beat in the right chest. Other obvious anomalies included right sided cleft lip with cleft palate. Chest radiograph revealed the coiled nasogastric tube in the blind proximal esophageal pouch. In addition, there was opacification of the right hemithorax with shift of the mediastinum to the right (Fig. 1). The ribs on the right side were crowded. Echocardiography showed normal intracardiac anatomy and left sided aortic arch.

From the Pediatric Surgery Unit, Department of Surgery, Ludhiana 141 008.

Reprint requests: Dr. Yogesh Kumar Sarin, Lecturer in Pediatric Surgery, Christian Medical College, Ludhiana 141 008.

Received for publication: August 3,1995;. Accepted: September 20,1995 Definitive repair of the esophageal atresia with division of tracheo-esophageal fistula was done soon after the admission. No lung tissue was seen in the right chest. Three hours post-operatively, the child had sudden cardiorespiratory arrest from which he could be revived. On fifth postoperative day, he had another cardiac arrest while on intermittent positive pressure ventilation, and this time he could not be resuscitated. The parents did not agree for an autopsy.

Discussion

While hypoplasia of the lung is a common association of esophageal atresia

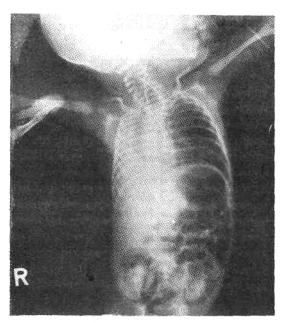

Fig. 1 Chest radiograph of the neonate taken pre-operatively. Note hyperinflated left lung and opacified right hemithorax.

with a quoted incidence of 2%(8), the more severe forms of pulmonary aplasia and agenesis are rare associations. Only 23 cases of severely underdeveloped lung in association with esophageal atresia have been recorded till 1989(1-7). There has been no predilection for sex or the side of agenesis/ aplasia of lung. Bilateral pulmonary agenesis has been reported in twice(2,3). association only associated anomalies noted with this combination include those involving the diaphragm. lip and palate. genitourinary tract, vertebrae and limbs.

The association of these two entities forms a lethal complex owing to the progressive respiratory embarrassment in neonate with already marked compromise of pulmonary reserve, and therefore, the protection of pulmonary system is the prime goal of the management. All such patients would require a prolonged course of intubation and intermittent ventilation. Mortality has been usually attributed to the associated cardiac anomalies (5,6).

REFERENCES

- . Booth JB, Berry CL. Unilateral pulmonary agenesis. Arch Dis Child 1967, 24: 361- 374.
- 2. DeBuse PJ, Morris G. Bilateral pulmonary agenesis, esophageal atresia and the first Arch syndrome. Thorax 1973, 28: 526-528.
- 3. Gibon Y, Borde J, Mitrofanoff P, *et al.* A propos d'une rare association malformative agenesis du pouon et dela coupole diaphragmatique gaudies associee a une atresie de l'oesopage. Chir Pediatr 1978, 19:261-267.

- 4. St Golladay E, Seibert J. Agenesis of the right lung with tracheoesophageal fistula and tracheal agenesis. Z Kinderchir 1980, 30: 315-330.
- Brerton RJ, Rickwood MK. Esophageal atresia with pulmonary agenesis. J Pediatr Surg 1983,18: 618-620.
- 6. Black PR, Welch KJ. Pulmonary agenesis (aplasia), esophageal atresia and tracheoesophageal fistula: A different treatment strategy. J Pediatr Surg 1986, 21: 936-938.
- 7. Hoffman MA, Superina R, Wesson DE. Unilateral pulmonary agenesis with esophageal atresia and distal tracheo-esophageal fistula: Report of two cases. J Pediatr Surg 1989, 24: 1084-1086.
- 8. Cudmore RE. Oesophageal atreisa and tracheo-esophageal fistula. *In:* Neonatal Surgery, 3rd edn. Eds. Lister J, Irwing IM. London, Butterworths, 1989, pp 231-258.