Moyamoya Syndrome

Manjith Narayanan M.A. Arvind R. Prema

We report a new association of coloboma of the iris and optic disc and eczema of the skin in a child who developed stroke due to Moyamoya syndrome.

Key words: Coloboma, Moyamoya disease.

Childhood stroke has varied etiology and it is commonly a result of vascular occlusion(1). Moyamoya disease is a rare type of cerebrovascular disease, which causes stroke in children. Though it is more commonly reported in Japan, it has been sporadically reported all over the world including India(1,2). The characteristic angiographic pattern of 'puff of smoke' is diagnostic of Moyamoya disease(3). We describe an association of Moyamoya syndrome with congenital malformations of the eye and eczema.

Case Report

A 9-year-old girl, the first born of seconddegree consanguineous parents, presented with a sudden onset of inability to move the left upper limb and a limp while walking. The onset was preceded by an episode of giddiness and blurring of vision, which lasted for 2-3

From the Institute of Social Pediatrics, Government Stanley Medical College and Hospital, Chennai 600 001, India.

Correspondence to: Dr. Manjith Narayanan, 4,Rohini Street, Rajaji Nagar, Villivakkam, Chennai-600049, India. E-mail-doctormn76@hotmail.com

Manuscript received: May 2, 2003; Initial review completed: July 22, 2003; Revision accepted: October 22, 2003. hours. The weakness evolved over a period of 12 hours and when she was brought to the hospital, she had dense left hemiplegia and left sided upper motor neuron facial palsy.

There was no past history of similar episodes or transient ischemic attacks. There was no history of headaches, vomiting, seizures, loss of consciousness, trauma, ear discharge, recent vaccination, fever or recent diarrheal disease. She had had an itchy, scaling skin rash all over her body since infancy, which had subsided now. She had decreased vision in her right eye from childhood. Her two siblings were normal.

examination revealed Physical conscious, alert child who had inferior coloboma of the right iris and microcornea of right eye (Fig. 1). Both carotid pulses were normal. There was no asymmetry of the limbs. On examination of the central nervous system, higher mental functions were normal. Acuity was reduced in the right eye to perception of movements. Tone was initially decreased on the left side, but later spasticity was present. Clinical course was marked by rapid improvement, and her muscle power improved to 4/5 (MRC grading) by the fourteenth day of hospital stay. Examination of the skin revealed large hypopigmented and hyperpigmented areas all over the body.

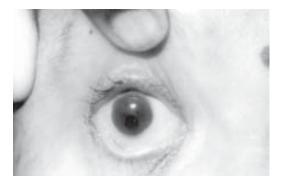

Fig. 1. Inferior coloboma of the iris and microcornea.

Active skin lesions were suggestive of atopic eczema. The lesions did not follow any photosensitive pattern of distribution. Nail dystrophy was present, hair was sparse and seborrheic dermatitis of scalp was present.

Slit lamp examination of the right eye revealed an inferonasal coloboma of the iris and anterior subcapsular opacities of the lens. Examination of the optic fundus revealed coloboma extending to the optic disc with pigmentation of the borders of the coloboma.

Complete blood counts, erythrocyte sedimentation rate, renal and liver function tests were normal. Coagulation profile was normal. Antinuclear antibody was negative. Screening tests for homocystinuria and porphyria were negative. Serology for leptospira was negative. Chest *X*-ray was normal and Mantoux test was negative.

CT brain showed an infarct in the right parietotemporal region. A right carotid angiogram was performed and the classical 'puff of smoke' appearance was seen in the right cerebral circulation (*Fig.* 2). Magnetic resonance angiogram revealed partially filled up circle of Willis on the left side and occlusion of the circle of Willis on the right side with extensive collaterals (*Fig.* 3).

Skin biopsy showed features suggestive of atopic eczema with spongiosis of the epidermis and basal cell degeneration mononuclear perivascular infiltrate in the upper dermis.

Discussion

Moyamoya disease is characterized by stenosis or occlusion of the terminal portions of the intracranial internal carotid arteries and the proximal portions of the anterior and the middle cerebral arteries associated with abnormal vascular networks in their vicinity visible as 'puff of smoke' on angiography.

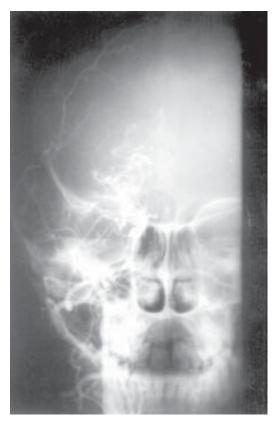

Fig. 2. Moyamoya collaterals on carotid angiogram.

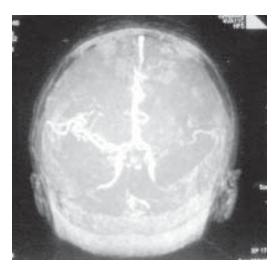

Fig. 3. MR angiogram showing interrupted right circle of Willis.

497

Findings of this nature bilaterally is considered definitive for Moyamoya disease; if unilateral is it termed as 'probable cases(3). Similar findings associated with other septemic conditions is called Moyamoya syndrome.

The etiology of this syndrome is unknown and is the source of continuous debate. However, the consensus is that the vascular stenosis is the primary lesion and the consequent cerebral ischemia results in the formation of collaterals(3). The cause for the arterial occlusion is, however, unknown. The associated anomalies and laboratory findings give a clue to the etiology of the disease(3).

Association with a particular ethnic group (Japanese), frequency of the disease in siblings and co-existence with other genetic diseases like Down syndrome and sickle cell anemia suggest a hereditary basis for the disease(3).

Association of Moyamoya syndrome with malformations of the eye, especially morning glory disc malformations and chorio-retinal colobomas have been reported previously(4-7). This in turn is frequently associated with base of skull malformations like basal meningoencephalocele, panhypopituitarism and midface malformations(6-8). This combination of anomalies of structures in close vicinity like the eye, base of skull and circle of Willis gives a clue that Moyamoya syndrome may be a consequence of a defect at the time of embryogenesis.

Skin lesions in the form of livedo reticularis has been reported in association with Moyamoya syndrome (Sneddon syndrome(9)). Association with atopic skin disease has also been reported as a part of cardiofaciocutaneous syndrome(10).

The present case showed a coloboma involving the iris and the optic disc, ipsilateral

malformation of the cerebral vessels in the form of Moyamoya syndrome and eczema. This combination has not been reported previously.

We conclude that it is important to consider the diagnosis of Moyamoya syndrome in a child with stroke and coloboma of the iris. Eczema in association with stroke should also create a suspicion of Moyamoya syndrome and carotid angiography should be performed after thrombocytopenia is excluded.

Acknowledgement

Prof. J.R. Daniel, Director (Retd.), Barnard Institute of Radiology. Government General Hospital, Chennai 600 003. MRI, MRA and Carotid Angioglarm for the child was done under his supervision. Dr. G. Ravichandran, Assistant Professor of Dermatology, Government Stanley Medical College, Chennai 600 001, gave expert dermatological opinion and performed Skin Biopsy for the case.

Contributors: MN and MAA managed the patient and drafted the manuscript. RP reviewed the manuscript.

Funding: None.

Competing interests: None stated.

REFERENCES

- Kaul S. Cerebrovascular disease in children. Indian Pediatrics 2000; 37: 159-171.
- Gosalakkal JA. Moyamoya disease a review. Neurol India 2002; 50: 6-10.
- Masuda J, Ogata J, Yamaguchi T. Moyamoya disease. *In:* Barnett HJM, Mohr JP, Stein BM, Yatsu FM. eds. Philadelphia. Stroke: Pathophysiology, Diagnosis and Management, 3rd edn., Churchill Livingstone 1998, pp 815-832.
- Hanson MR, Price RL, Rothner AD, Tomsak RL. Developmental anomalies of the optic disc and carotid circulation. A new association. J Clin Neurophthalmol 1985; 5: 3-8.

- Krishnan C, Roy A, Traboulsi E. Morning glory disk anomaly, choroidal coloboma, and congenital constrictive malformations of the internal carotid arteries (Moyamoya disease). Ophthalmic Genet 2000; 21: 21-24.
- Bakri SJ, Siker D, Masaryk T, Luciano MG, Traboulsi EI. Ocular malformations, Moyamoya disease, and midline cranial defects: A distinct syndrome. Am J Ophthalmol 1999;127: 356-357.
- Komiyama M, Yasui T, Sakamoto H, Fujita K, Sato T, Ota M, et al. Basal meningoencephalocele, anomaly of optic disc

- and panhypopituitarism in association with Moyamoya disease. Pediatr Neurosurg 2000; 33: 100-104.
- Gorrotxategi P, Reguilón MJ, Gaztañaga R, Hernández Abenza J, Albisu Y. Moyamoya disease in a child with multiple malformations. Rev Neurol 1995, 23: 403-405.
- 9. Scott IA, Boyle RS. Sneddon's syndrome. Aust N Z J Med 1986;16:799-802.
- Ishiguro Y, Kubota T, Takenaka J, Maruyama K, Okumura A, Negoro T, et al. Cardiofaciocutaneous syndrome and Moyamoya syndrome. Brain Dev 2002; 24: 245-249.

Opsoclonus Myoclonus Syndrome: Response to Plasmapheresis

Sheela S.R. P.J. Mani*

An 18-month-old with idiopathic opsomyoclonus, refractory to therapy with ACTH, corticosteroids, and clonazepam received plasmapheresis along with oral corticosteroids and azathioprine. The subject improved dramatically following this treatment. Anticerebellar antibodies were detected from the plasma in this patient and in a 2½-year-old girl with cerebellar ataxia secondary to an adrenal ganglioneuroma.

Key words: Opsoclonus myoclonus syndrome, Plasmapheresis, Antineuronal antibodies.

From the Department of Pediatrics Indira Gandhi Co-operative Hospital, Kadavanthra, Cochin, and *Department of Nephrology, Lourdes Hospital, Cochin, Kerala.

Correspondence to: Dr. Sheela S.R., G-79, 'Ujjayni' Panampilly Nagar, Cochin 682 036, Kerala, India. E-mail: sheelaknpn@hotmail.com

Manuscript received: July 18, 2003; Initial review completed: September 1, 2003; Revision accepted: October 27, 2003. Opsoclonus-myoclonus syndrome (OMS) is a rare neurological disorder characterized by progressive opsoclonus (irregular, rapid, horizontal and vertical eye movements), myoclonus, cerebellar dysfunction and severe hypotonia. Evidence for an autoimmune mechanism includes the presence of serum autoantibodies to several neural antigens and improvement of symptoms with immunosuppressive therapy.

Plasmapheresis has been described as a modality of treatment in idiopathic OMS(1). We report the beneficial effects of plasmapheresis in, to the best of our knowledge, in the youngest patient of OMS in the world literature. We also found the presence of antineuronal antibodies in 2 subjects with OMS, which indicate its autoimmune etiology.

Case Report

An 18-month-old male boy born of non consanguineous marriage was brought with complaints of instability of gait, chaotic eye movements and severe irritability, since one year of age, following an attack of fever. He was asymptomatic till then, with normal