LETTERS TO THE EDITOR

reported as sensitive in routine disk diffusion susceptibility test(6).

The present study highlights the incidence of ESbL producing Klebsiella isolates among in Gulbarga. Patients neonates with septicemia due to these isolates are unlikely to respond to the penicillins, cephalosporins and aztreonam, since these organisms may not appear resistant to these antimicrobial agents by conventional disc diffusion criteria. Hence, microbiology laboratories should look for ESbL production routinely and explicitly report their presence in order to avoid the undesired effects of multidrug resistance and also appropriate therapy can be instituted.

Acknowledgement

We want to thank the Dean, M.R. Medical College, Gulbarga; the District Surgeon, Government General Hospital, Gulbarga; the Medical Superintendent, Sangameshwar Hospital, Gulbarga; and Dr. Srikanth SW, Professor, Department of Pediatrics, M.R. Medical College for their kind cooperation extended in obtaining the clinical samples, and Gulbarga University, Gulbarga, for the facilities.

Chronic Vomitting - Impacted Foreign Body in Lower Esophagus

Foreign body ingestion in children is a known health hazard. A 3-year-old boy with recurrent daily vomitting for the past 2 years, associated with dysphagia for the last one year was referred to our hospital. Vomiting was nonprojectile and contained ingested foods without bile or blood. The child could accept only Vinod Kumar C.S., Neelagund Y.F., From the Department of PG Studies & Research in Microbiology,

> Gulbarga University, Gulbarga 585 106, India.

REFERENCES

- Agarwal R, Savkar N, Deorari A. Sepsis in the Newborn. Indian J Pediatr 2001; 68: 1143-1147.
- Abigail S, Mathai E, Jesudasan MV, John TJ. Ceftazidime resistance among *Klebsiella pneumoniae* in south India. Indian J Med Res 1995; 102: 53-55.
- Jerestin BH, Vandana Agarwal, Pathak M, Saoji AM. Extended spectrum b-lactamase mediated resistance to third generation cephalosporins in *Klebsiella pneumoniae* in Nagpur, Central India. Indian J Med Res 1997; 105: 158-161.
- 4. Jacoby GA. Antimicrobial resistant pathogens in the 1990s. Annu Rev Med 1996; 47. 169-179.
- Sirot D. Extended-spectrum plasmid-mediated betalactamases. Antimicrob Agents Chemother 1995; 36: 19-34.
- Paterson DL, Gottberg A V, Mohapatra S. In vitro susceptibility and clinical outcome of bacteremia due to ESbL producing *K. pneumoniae*. Clin Infect Dis 1998; 27: 956-960.

liquids taken in slow sips in recumbent position. Examination revealed a pale (hemoglobi-75 g/dL), poorly thriving child with Grade 3 protein energy malnutrition and bitot spots. Fundus examination, renal function tests, liver function tests and X ray chest were normal. Conservative management with prokinetic agents and fluids was initiated. Barium swallow revealed a filling defect at the lower end of esophagus. Subsequent esophagoscopy (*Fig. 1*) showed a fruit of *Zizuphus jujuba* (Indian Plum) impacted against lower esophagus. Dormia basket

INDIAN PEDIATRICS

VOLUME 41-JANUARY 17, 2004

LETTERS TO THE EDITOR

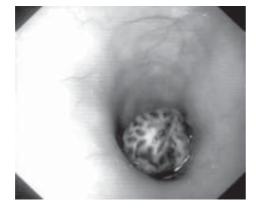

Fig. 1. Endoscopically visualized vegetative foreign body in esophagus.

removal of seed was accomplished. A stricture at lower end of esophagus with surrounding normal mucosa was noted. Esophageal dilation done subsequently has allowed the child to partake solid foods.

In children the commonest site of esophageal foreign body impaction is post cricoid area(1,2). All foreign bodies impacted in the esophagus should be removed within 24 hours because of the risk of perforation and serious fistula formation(3). Most reported cases of chronic esophageal foreign body are lodged for a few months before removal. Only a

single report exists of chronic vegetative esophageal foreign body impacted in the middle esophagus(3). In our case, a vegetative foreign body remained impacted in the lower end of esophagus for a prolonged 2-year duration. The stricture noted may be prior to or might have occurred secondary to the impactions since seeds of *Zizuphus jujuba* are spiky leading to trauma and fibrosis; impaction was longstanding; and dysphagia developed a year later after the onset of vomiting.

Renu Desphande, Somashekhar Nimbalkar,

From the Department of Pediatrics, Pramukhswami Medical College, Karamsad, Gujarat 388 325, India. E-mail: peds somu@yahoo.co.uk

REFERENCES

- 1. Taylor RB. Esophageal foreign bodies. Emerg Med Clin North Am 1987; 5: 301-311.
- Al-Qudah A, Daradekh S, Abu-Khalar M. Esophageal foreign bodies. Eur J Cardiothorac Surg 1998; 13: 494-498.
- Seo JK, Therapeutic endoscopy: Removal of gastrointestinal foreign bodies in children. Chung Hua Min Kao Hsiao Est Ko I Hsuen Hui Isa Chih 1997; 38: 183-186.