Neonatal Dengue Infection

A 23-year-old woman with term pregnancy was admitted in our hospital with high fever, headache and myalgia for 7 days. Dengue NS1 antigen and IgM antibodies against dengue virus were positive, whereas IgG antibody test was negative. She delivered on the 3rd day of admission, and had severe postpartum hemorrhage, subconjuctival hemorrhage, and bilateral pleural effusion. Severe thrombocytopenia was present (platelet count 8×10^9 /L). Repeated transfusions of blood, fresh frozen plasma and platelets were needed. Platelet count started rising on the 4th postnatal day, and after that she gradually recovered. A female baby was delivered vaginally on day-6 of maternal illness; birth weight was 2.7 kg, and APGAR scores were 7/10 and 9/10 at 1 and 5 minutes, respectively. Baby developed fever on day-3; the sepsis screen was negative. Dengue NS1 antigen was positive, and IgM and IgG antibody tests were negative. Blood culture was sterile. The fever initially settled but again appeared on day-10, and the infant had refusal of feeds, tachypnea, tachycardia, hepatomegaly and lethargy. Intravenous fluids were administered. Petechial lesions were noted on day-11; platelet count was $10\times10^9/L$. Platelet transfusions and supportive management were provided. Baby recovered well and was discharged on day-20 of life on breast feeds.

Dengue fever presenting in neonatal period is unusual [1-3]. During the dengue fever epidemics, if a pregnant woman gets primary infection in late pregnancy and delivers at the height of viremia, both the mother and newborn are at risk of life-threatening complications [4]. A newborn with dengue infection should be vigilantly monitored for the warning signs well into the second week of life before being considered for discharge, especially during epidemics.

SRIRAM POTHAPREGADA

Department of Pediatrics, Indira Gandhi Medical College and Research Institute, Puducherry, India. psriram_ped@yahoo.co.in

REFERENCES

- Choudhary SP, Gupta RK, Kishan J. Dengue shock syndrome in newborn-A case series. Indian Pediatr. 2004;41:397-9.
- Petdachal W, Sila'on J, Nimmannitya S, Nisalak A. Neonatal dengue infection: report of dengue fever in a 1day old infant. Southeast Asian J Trop Med Public Health. 2004;35:403-7.
- Chin PS, Khoo APC, Asma Hani AW, Chem YK, Norijah I, Chua KB. Acute dengue in neonate secondary to perinatal transmission. Med J Malaysia. 2008;63:265-6.
- Maroun SL, Marliere RC, Barcellus RC, Barbosa CN, Ramos JR, Moreira ME, et al. Case report: vertical dengue infection. J Pediatr (Rio J). 2008;84:556-9.

Bilateral Exudative Retinal Detachment in Septo-Optic Dysplasia

A borderline premature infant was referred to us for routine ophthalmological examination because routine antenatal ultrasound scan showed unilateral ventriculolomegaly. Initial examination revealed unremarkable anterior segments, bilateral inferior optic disc coloboma with subretinal fluid, and white fleck deposits at inferior retina. At nine months of age, nystagmus was detected; left eye was microphthalmic and esotropic – about 30° by Hirschberg estimation. Fundus showed bilateral pale optic discs with inferior optic disc coloboma, macular hypoplasia, nasal retinal detachment (RD) not involving macular in right eye (Web Fig. 1a), and fully detached retina in left eye (Web Fig. 1b). No other family member had a similar problem. Clinical examination during initial presentation revealed subtle dysmorphic features, frontal bossing, prominent occiput, undescended testes, and micropenis (1.5 cm). Patient had

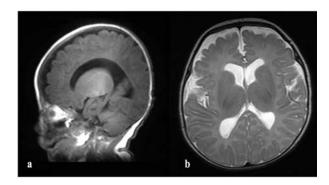

FIG. 1 Magnetic resonance image (MRI) sagittal plane (a) showing absence of corpus callosum, and axial plane (b) showing mild ventriculomegaly.

hypocortisolism (cortisol 124 nmol/L) and low IGF-1 (43 ng/mL). Other hormones were normal. MRI brain showed ventriculomegaly, atrophic corpus callosum, and absent anterior pituitary gland (*Fig.* 1a and 1b). Chromosome karyotyping and cytogenetic analysis were normal. He was treated with oral hydrocortisone and intramuscular testosterone. Parents declined further eye treatment.

Septo-optic dysplasia (SOD), also known as de Morsier syndrome [1], is a rare congenital anomaly with highly heterogeneous phenotype. The causes of this early brain midline dysembryogenesis are unknown, but the most frequently suggested etiologies relate to embryonic vascular insult. Familial cases point to a mutation in a developmental genes (HESX1, SOX2, SOX3) [2]. Diagnosis of SOD involves the presence of two out of the triad of (a) optic nerve hypoplasia, (b) neuro-radiological imaging of midline brain defects (absent septum pellucidum, corpus callosum agenesis), and (c) hormonal deficiency (hypopituitarism) [3]. In our patient, SOD was diagnosed as he had atrophy of septum pellucidum and low level of cortisol, IGF-1 and testosterone. To our knowledge, the association of exudative RD in the setting of SOD has not been previously reported. Our patient had bilateral optic disc coloboma that may have led to bilateral exudative RD. In optic disc colobomas, the peripapillary retina extends into the anomalous peripapillary scleral defect. The retinal tissue within the defect has been observed to be thinner, incompletely developed, and atrophic; and sometimes the retina is detached in this area. A few cases of SOD associated with persistent fetal vasculature, peripheral retinal non-perfusion and neovascularization have been earlier reported [4,5].

st Maftuhim Addenan and Choo May May

University of Malaya Eye Research Centre, Department of Ophthalmology, University of Malaya Medical Centre, Kuala Lumpur, Malaysia.
*maf_add@yahoo.com

REFERENCES

- De Morsier G. Studies on malformation of cranioencephalic sutures. III. Agenesis of the septum lucidum with malformation of the optic tract. Schweiz Arch Neurol Psychiatr. 1956;77:267-92.
- 2. Kelberman D, Dattani MT. Septo-optic dysplasia novel insights into the aetiology. Horm Res. 2008;69:257-65.
- Izenberg N, Rosenblum M, Parks JS. The endocrine spectrum of septo-optic dysplasia. Clin Pediatr. 1984;23:632-6.
- Jordan MA, Montezuma SR. Septo optic dysplasia associated with congenital persistent fetal vasculature, retinal detachment and gastroschisis. Retina Cases and Brief Reports. 2015;9:123-6.
- Kiernan DF, Al-Heeti O, Blair MP, Keenan DJ, Lichtenstein SJ, Tsilou ET, *et al.* Peripheral retinal nonperfusion in septo-optic dysplasia (de Morsier syndrome). Arch Ophthalmol. 2011;129:671-3.

Correspondence

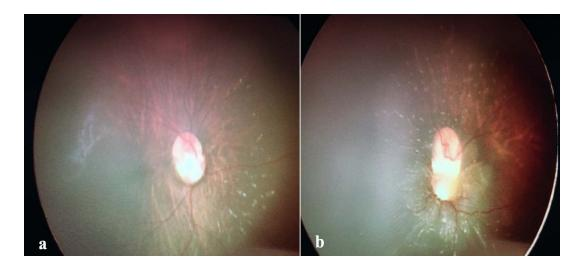

Web Fig. 1 Fundus examination of right eye (a) showing inferior optic disc coloboma with nasal retinal detachment, and left eye (b) showing inferior optic disc coloboma with total retinal detachment.