# **Primary Amebic Meningoencephalitis**

RUCHI RAI D K Singh A K Srivastava Anudita Bhargava\*

#### ABSTRACT

We report an 8 month-old infant with primary amebic meningoencephalitis (PAME) due to Naegleria fowleri. The child was treated with amphotericin B, chloramphenicol and rifampicin for 3 weeks. PAME is an almost universally fatal condition with very few survivors till date. Our patient was one of the rare survivors who recovered after treatment and was discharged without any residual neurological deficit.

Key words: Ameba, Naegleria, Meningoencephalitis.

*Naegleria fowleri* is a rare cause of meningoencephalitis in humans. It is capable of producing a fatal fulminant primary amebic meningoencephalitis, which usually results in death in 5-10 days(1). Very few patients are reported to survive after acquiring this infection(2,3). We report a rare case of an 8 month old infant who survived *Naegleria* meningoencephalitis.

## CASE REPORT

An 8-month old male baby weighing 6 kg presented with high grade fever for 4 days, one episode of convulsion and altered sensorium. There was history of giving bath in pond water many times in last 1 month. On admission, the child was febrile with tachycardia and tachypnea. Anterior fontanel was level and patient had mild pallor. Glasgow coma

scale was 8 and there was generalized hypertonia without any neurological deficits. Pupils were normal and there was no cranial nerve palsy. Liver was palpable 4 cm below the costal margin and the spleen was palpable 2 cm below the costal margin. A provisional diagnosis of pyogenic meningitis was made, a lumbar puncture was done and the patient was started on antibiotics along with intravenous fluids and supportive therapy. Investigations revealed: hemoglobin 8g/dL, total leukocyte count 12,800/mm<sup>3</sup> with 58% neutrophils and 37% lymphocytes, platelet count 3.8lacs/mm<sup>3</sup>, serum sodium 133.8 meq/L and serum potassium 3.4 meq/ L. Urine examination was normal, and renal and liver functions were normal. The cerebrospinal fluid (CSF) examination showed a sugar of 109.8 mg/dL, protein of 63.9 mg/dL with a cell count of 50 cells/ mm<sup>3</sup> (90% lymphocytes and 10% poly-morphs). Gram stain and culture of the CSF did not reveal any bacteria. An India ink preparation was made to look for fungus which incidentally showed flagellate form of the motile Naegleria fowleri (Fig.1). The child was started on amphotericin B (1.5mg/kg/day) and intravenous chloramphenicol (100mg/kg/day) and oral rifampicin (20mg/kg/day) from day 2 of admission. The patient's sensorium gradually improved and he became afebrile and fully conscious by day 7. MRI revealed a small focal well defined rounded lesion (9mm) in the left frontal lobe with peripheral hypointense rim and central hyperintensity (Fig.2). There was also a focal ill defined T<sub>2</sub> hyperintense lesion seen in the left cerebellar hemisphere. Treatment was continued for 21 days and the patient was discharged. The patient came for follow up and was well 2 months after discharge.

## DISCUSSION

Many free living small ameba like *Naegleria fowleri*, *Acanthamoeba* and *Balamuthia* are capable of causing disease in humans. They infect the central nervous system and cause 2 types of infections. One is the more acute form which is almost universally fatal and occurs in previously healthy individual. This form is known as PAME and is caused by *Naegleria*. The other form is a more chronic form known as chronic granulomatous amebic meningoencephalitis. This is caused by *Acanthameba* and

INDIAN PEDIATRICS

From the Departments of Pediatrics and Microbiology<sup>\*</sup>, MLN Medical College, University of Allahabad, Allahabad, UP, India.

Correspondence to: Dr Ruchi Rai, Assistant Professor, SN Children Hospital, Church Lane, Allahabad 211 002 UP, India. E-mail: drruchi.rai@indiatimes.com Manuscript received: December 12, 2007; Initial review completed: January 24, 2008; Revision accepted: March 11, 2008.

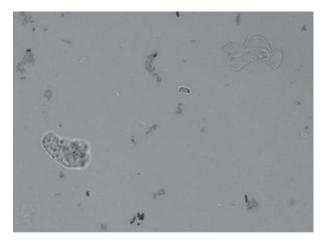

Fig. 1 Motile form of Naegleria fowleri in cerebrospinal fluid.

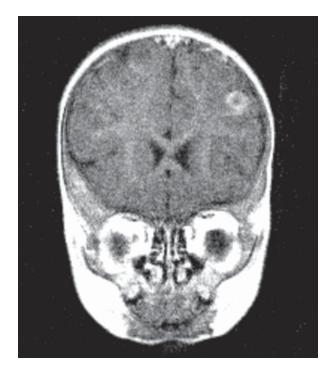

FIG. 2 MRI Brain showing well-defined lesion with a peripheral hypointense rim and cental hyperintensity.

*balamuthia*(4). These free living amebas can be found in natural bodies of water and usually there is history of bathing in a river or a pond.

The incubation period of PAME is 5-15 days. The clinical picture is similar to that of pyogenic meningitis. Routine laboratory tests are not helpful in distinguishing it from other causes of meningoencephalitis. The cerebrospinal fluid shows raised proteins, normal or decreased glucose, pleocytosis with high count of white as well as red blood cells. *Naegleria* can be identified on a wet mount examination of the CSF by its morphology and motility(5). PAME caused by *Naegleria* is a medical emergency. Only few patients have survived till date. Early diagnosis and treatment may have played a role in their survival. Several drugs like amphotericin B, miconazole, and rifampicin have been used(6). Amphotericin B at a dose of 1-1.5mg/ kg/day alone or in combination with miconazole, rifampicin, and sulpha drugs may be used(7).

*Contributors:* RR was involved in concept, design and drafting of manuscript and will act as a guarantor. DKS was involved in analysis and interpretation of data. AKS and AB were involved in revising of manuscript and final approval.

Funding: None.

Competing Interest: None stated.

#### References

- Seidel JS. Naegleria, Acanthamoeba, and Balamuthia. In: Feigin RD, Demmler GJ, Cherry JD, Kaplan SL, eds. Textbook of Pediatric Infectious Diseases. 5th ed. Pennsylvania: Saunders: 2004. p. 2748-2755.
- 2. Jain R, Prabhakar S, Modi M, Bhatia R, Sehgal R. *Naegleria* meningitis: a rare survival. Neurol India 2002; 50: 470-472.
- 3. Brown RL. Successful treatment of primary amebic meningoencephalitis (PAM). Arch Intern Med 1991; 151: 1201-1202.
- Martinez AJ. Free living amoebas: Infection of the central nervous system. Mt Sinai J Med 1993; 60: 271-278.
- Poungvarin N, Jariya P. The fifth nonlethal case of primary amoebic meningoencephalitis. J Med Assoc Thai 1991; 74: 112-115.
- Carter RF. Sensitivity to amphotericin B of a *Naegleria* species isolated from a case of primary amebic meningoencephalitis. J Clin Pathol 1969; 22: 470-474.
- 7. Loschiavo F, Ventura-Spagnolo T, Sessa E, Bramanti P. Acute primary meningoencephalitis from entamoeba *Naegleria fowleri*: Report of a clinical case with a favourable outcome. Acta Neurol (Napoli) 1993; 15: 333-340.

INDIAN PEDIATRICS